

NIFTP addendum to the RCPath Dataset for thyroid cancer histopathology reports

June 2016

Authors: Dr Sarah J Johnson, Royal Victoria Infirmary, Newcastle upon Tyne
Professor TJ Stephenson, Sheffield Teaching Hospitals NHS Foundation Trust
Dr David N Poller, Portsmouth Hospitals NHS Trust

Unique document number	A1
Document name	NIFTP addendum to the RCPath Dataset for thyroid cancer histopathology reports
Version number	1
Produced by	Dr Sarah J Johnson, Professor TJ Stephenson, Dr David N Poller
Date active	June 2016
Date for review	February 2017 when the 2014 dataset is reviewed
Comments	This document is an explanatory statement on NIFTP (non-invasive follicular thyroid neoplasm with papillary-like nuclear features) and is an addendum to the current (February 2014) Dataset for thyroid cancer histopathology reports. It has been issued to provide interim guidance for pathologists to understand the NIFTP terminology and explain how and when to apply it.
	Dr Lorna Williamson
	Director of Publishing and Engagement

The Royal College of Pathologists 4th Floor, 21 Prescot Street, London E1 8BB

Tel: 020 7451 6700 Web: <u>www.rcpath.org</u>

Registered charity in England and Wales, no. 261035 © 2016, The Royal College of Pathologists

This work is copyright. You may download, display, print and reproduce this document for your personal, non-commercial use. Apart from any use as permitted under the Copyright Act 1968 or as set out above, all other rights are reserved. Requests and inquiries concerning reproduction and rights should be addressed to The Royal College of Pathologists at the above address. First published: 2016





NIFTP (non-invasive follicular thyroid neoplasm with papillary-like nuclear features) – an explanatory statement

Background

On 14 April 2016 an article was published proposing the new term of 'NIFTP (non-invasive follicular thyroid neoplasm with papillary-like nuclear features)' for a carefully defined subset of non-invasive encapsulated follicular variant papillary thyroid carcinoma (FVPTC).¹ This proposal followed an international multidisciplinary consensus study (the UK representative was Dr David N Poller, Portsmouth). The term has been welcomed internationally, because it avoids the label of 'cancer' for a very low-risk tumour.² NIFTP tumours are follicular-derived tumours with a very low risk of malignancy that may harbour RAS gene mutations, PAX8/PPARG translocations and THADA fusions. BRAF V600E mutations are not identified in NIFTP tumours if the strict diagnostic criteria for NIFTP are applied.

Criteria for diagnosis

Non-invasive encapsulated FVPTCs (eFVPTCs) are discussed in the existing RCPath Dataset for Thyroid Cancer Histopathology Reports in section 5.3.2 on page 11.3

For a diagnosis of NIFTP, the criteria are strict. The entire capsule of the lesion must be embedded and examined histologically, and the following criteria should be met (see Figure 1 and references 1, 4 and 5).⁴⁻⁵ In diagnosing NIFTP tumours attention should be given to uniform and careful tissue fixation and tissue processing of the specimen as it is well known that suboptimal tissue fixation may give rise to artefactual nuclear clearing and features that may in some cases mimic a NIFTP type tumour. The diagnosis of NIFTP tumours should not be attempted on frozen sections as the nuclear features of NIFTP and the capsule of the lesion and invasion of the surrounding thyroid cannot be adequately assessed on frozen section.

Inclusion criteria – major features:

- encapsulation or clear demarcation
- follicular growth pattern with less than 1% papillae
- if solid, trabecular or insular patterns seen these in total should be less than 30% of the total tumour volume
- no psammoma bodies
- nuclear features of papillary thyroid carcinoma (enlargement, crowding/overlapping, elongation, irregular contours, grooves, pseudoinclusions, chromatin clearing)
- nuclear score should be 2 or 3 (see Figure 2).

Inclusion criteria – minor features:

- dark colloid
- irregularly shaped follicles
- 'sprinkling sign'
- follicles cleft from stroma
- multinucleated giant cells within follicles.

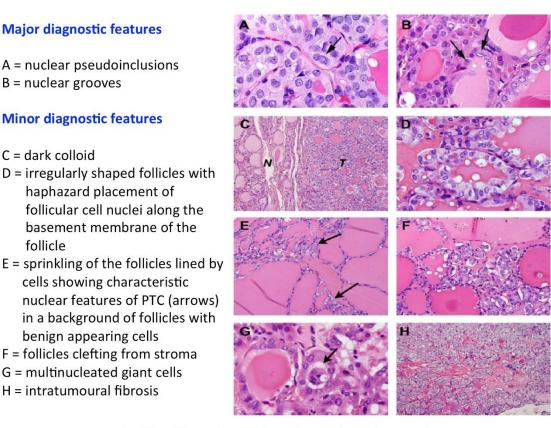

Adapted from Nikiforov Y et al JAMA Oncology 2016 doi:10.1001/jamaoncol.2016.0385 with permission

Figure 1: Major and minor diagnostic features of NIFTP

Exclusion criteria:

- any capsular or vascular invasion; but if the whole capsule has not been examined thoroughly then the default diagnosis is still non-invasive encapsulated FVPTC (eFVPTC) and it is NOT a NIFTP
- true papillary structures in more than 1% of tumour volume
- psammoma bodies

Major diagnostic features

Minor diagnostic features

haphazard placement of follicular cell nuclei along the basement membrane of the

cells showing characteristic

benign appearing cells F = follicles clefting from stroma G = multinucleated giant cells H = intratumoural fibrosis

B = nuclear grooves

C = dark colloid

follicle

A = nuclear pseudoinclusions

- infiltrative border
- tumour necrosis (not associated with FNA)
- increased mitoses (defined as at least 3 per 10 hpf)
- cell/morphological characteristics of any other papillary thyroid carcinoma variant (e.g. tall cell, columnar cell, cribriform morular, diffuse sclerosing, etc.)
- oncocytic lesion.

Likely behaviour

These tumours, when diagnosed carefully as above, have a very low risk of adverse outcome, with a low recurrence rate that is likely to be less than 1% in the first 15 years.1 There is now good evidence to suggest that treatment of NIFTP tumours may be deescalated to lobectomy alone without the necessity for completion thyroidectomy or radioiodine treatment, subject to local case-based multidisciplinary discussion and also future confirmation of this principle by UK and other international professional bodies such as The British Thyroid Association, The British Association of Endocrine and Thyroid Surgeons and The American Thyroid Association.

Criteria for scoring the nuclear features of suspected NIFTP lesions

Nuclear score: sum of three nuclear features (each 0 or 1) Total score will vary between 0 and 3 A score of 2 or 3 is required for a diagnosis of NIFTP Nuclear features: Absent/insufficiently expressed (0) Present/sufficient (1) 1. Size and shape Enlargement Elongation Overlapping 2. Membrane irregularities Irregular contours Grooves **Pseudoinclusions** 3. Chromatin characteristics Chromatin clearing Margination of chromatin to membrane Glassy nuclei Slight changes not Adapted from Nikiforov Y et al JAMA Oncology 2016 doi: 10.1001/jamaoncol.2016.0385 with permission sufficient to call 'Yes'

Figure 2: Criteria for scoring the nuclear features of suspected NIFTP lesions

The future

The new term has been accepted for inclusion in the revised WHO 'Blue Book' for thyroid tumours, due 2017, and will then have an International Classification of Disease (ICD) code. This addendum has been issued to provide interim guidance for pathologists to understand the NIFTP terminology and explain how and when to apply it.

Reporting

While the term embeds into international thyroid diagnostic parlance, and pending publication of the new WHO 'Blue Book', we recommend that 'NIFTP (non-invasive follicular thyroid neoplasm with papillary-like nuclear features)' is used in conjunction with the current terminology for maximum clarity. Importantly, 'NIFTP' should only be used when all the criteria listed above are met. For example, the diagnosis could be given with wording such as 'Non-invasive encapsulated follicular variant of papillary thyroid carcinoma, also now referred to as NIFTP (non-invasive follicular thyroid neoplasm with papillary-like nuclei)' or even as 'NIFTP, formerly known as non-invasive encapsulated follicular variant of papillary thyroid carcinoma'.

UKEPS position statement

The above is also the advice of the UK Endocrine Pathology Society, as given in their May 2016 position statement (www.ukeps.com/NIFTP Position Statement.html).

Implications for cytology

Most NIFTP lesions are likely to have yielded pre-operative cytology in the Thy3a, Thy3f or Thy4 categories. There is a possibility that NIFTP could yield diagnostic Thy5 cytology, indicating papillary thyroid carcinoma, producing a mismatch with a benign neoplasm histology diagnosis. This has challenging implications for multidisciplinary teams (MDTs) and also the calculations of cytology-histology accuracy and resulting risks of malignancy. 6-8 Pending advice from the RCPath's Cytology Terminology Group and The British Association for Cytopathology, and further evidence of accuracy of radiological prediction, we advise vigilance when reporting thyroid cytology and discussing cases in MDT meetings, especially for those lesions with a well-circumscribed outline on ultrasound when the alternative possibility of NIFTP should be flagged.

Additional NIFTP resource

www.NIFTP.org

References

- 1. Nikiforov YE, Seethala RR, Talini G *et al.* Nomenclature revision for encapsulated follicular variant of papillary thyroid carcinoma a paradigm shift to reduce overtreatment of indolent tumours. *JAMA Oncology* doi:10.1001/jamaoncol.2016.0385
- 2. Patel KN. Noninvasive encapsulated follicular variant of papillary thyroid "cancer" (or not) time for a name change. *JAMA Oncology* doi:10.1001/jamaoncol.2016.0714
- 3. Stephenson TJ, Johnson SJ. *Dataset for thyroid cancer histopathology reports.* London: The Royal College of Pathologists, 2014.
- 4. Thompson LDR. Update on follicular variant of papillary thyroid carcinoma with an emphasis on new terminology: noninvasive follicular thyroid neoplasm with papillary-like nuclear features. *Diagn Histopathol* 2016;22;171–178.
- 5. Noninvasive follicular thyroid neoplasm with papillary-like nuclei. In: *Diagnostic* Thompson LDR, Wenig BM, Muller S, Nelson B (eds). *Pathology Head & Neck.* Amirsys Elsevier, 2016, pp 954-957.
- 6. Strickland KC, Howitt BE, Marqusee E *et al.* The impact of non-invasive follicular variant of papillary thyroid carcinoma on rates of malignancy for fine-needle aspiration diagnosis categories. *Thyroid* 2015;25:987–992.
- 7. Faquin WC, Wong LQ, Afrogheh AH *et al.* Impact of reclassifying noninvasive follicular variant of papillary thyroid carcinoma on the risk of malignancy in The Bethesda System for Reporting Thyroid Cytopathology. *Cancer Cytopathol* 2016;124:181–187.
- 8. Maletta F, Massa F, Torregrossa L *et al.* Cytological features of "non-invasive follicular thyroid neoplasm with papillary-like nuclear features" and their correlation with tumor histology. *Human Pathol* 2016, Apr 13. pii:S0046-8177(16)30033-8. doi:10.1016/j.humpath.2016.03.014